COR2ED THE HEART OF MEDICAL EDUCATION

CHRONIC HYPOPHOSPHATEMIA: DIFFERENTIAL DIAGNOSIS IN CHILDREN AND ADULTS

AN INDEPENDENT HUB SESSION 13th May 2024

DEVELOPED BY COR2ED

COR2ED, develops and implements high quality Independent Medical Education programmes to help improve the health of patients globally.



Acknowledgement and disclosures

This Rare Bone Disease ECE Hub session is supported through an independent educational grant from Kyowa Kirin. The programme is therefore independent, the content is not influenced by the supporter and is under the sole responsibility of the experts.

Please note: The views expressed within this programme are the personal opinions of the experts. They do not necessarily represent the views of the experts' institution, employer, organisation or other group or individual. The patient cases and associated information are used for learning purposes and are a courtesy of the experts.

Expert disclosures:

- Prof. Maria Luisa Brandi has received financial support/sponsorship for research support, consultation, or speaker fees from the following companies: Abiogen, Aboca, Alexion, Amgen, Amolyt, Amorphical, Ascendis, Bruno Farmaceutici, Calcilytix, CoGeDi, Echolight, Eli Lilly, Enterabio, Gedeon Richter, Italfarmaco, Kyowa Kirin International, Menarini, Monte Rosa, Personal Genomics, Smoke Free World Foundation, SPA, Takeda, Theramex, UCB.
- Prof. Outi Mäkitie has received financial support/sponsorship for consultation or speaker fees from the following companies: Alexion, Ascendis Pharma, BridgeBio Pharma, Kyowa Kirin International, Merck, Sandoz, Ultragenyx Pharmaceutical Inc.

THIS PROGRAMME HAS BEEN DEVELOPED BY TWO EXPERTS

Prof. Maria Luisa Brandi Endocrinologist Vita-Salute University, Italy







CHRONIC HYPOPHOSPHATEMIA: DIFFERENTIAL DIAGNOSIS IN CHILDREN AND ADULTS

INTRODUCTION AND COMMON CHALLENGES

PHOSPHATE HOMEOSTASIS KEY PLAYERS

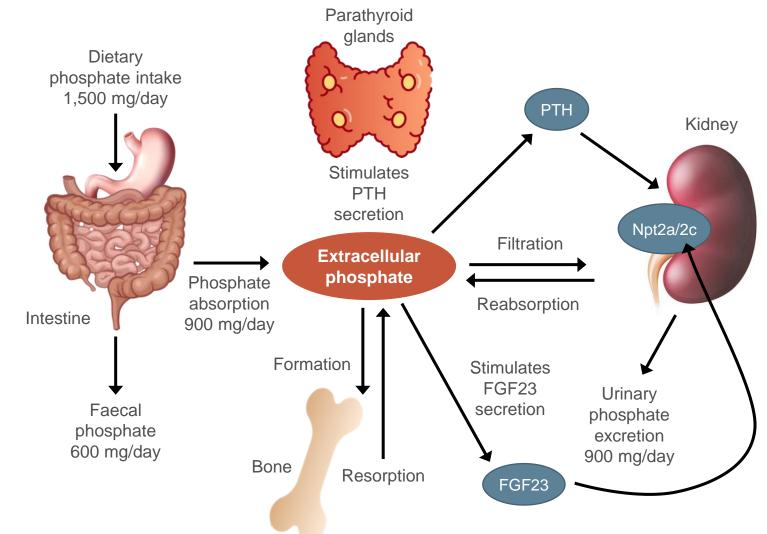

FGF23, fibroblast growth factor 23; Npt2a/2c, sodium-dependent phosphate transport protein 2a/2c; PTH, parathyroid hormone Adapted from: Komaba H and Fukagawa M. Kidney Int. 2016;90:753-63

HYPOPHOSPHATEMIA IN CHILDREN AND ADULTS UNDERSTANDING THE CONDITION

What is it?

 A condition characterised by abnormally low levels of phosphate in the blood, resulting from impaired phosphate regulation, renal dysfunction or genetic disorders

• Hypophosphatemia has broad origins:

- FGF23 mediated:
 - X-linked hypophosphatemia (XLH): Genetic disorder leading to excessive FGF23 production
 - Tumour-induced osteomalacia (TIO): Overproducing FGF23 leading to phosphate wasting
- Non-FGF23 mediated:
 - Dietary: Inadequate phosphate intake or malnutrition
 - Renal tubular effects: Causing phosphate wasting
 - Soft tissue: Alkalosis leading to phosphate shifts

HYPOPHOSPHATEMIA IN CHILDREN AND ADULTS UNDERSTANDING THE CONDITION

What is it?

- A condition characterised by abnormally low levels of phosphate in the blood, resulting from impaired phosphate regulation, renal dysfunction or genetic disorders
- Chronic hypophosphatemia has a negative impact on^{1,2}:
 - Bone growth and quality
 - Muscle structure and function
 - Dental mineralisation

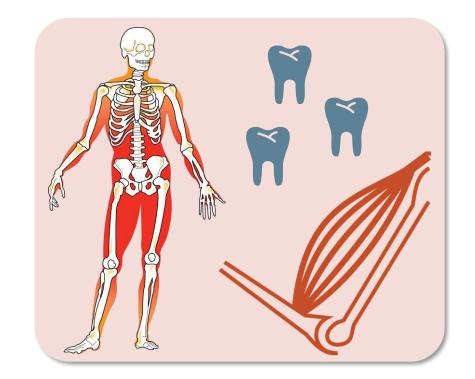

CHRONIC HYPOPHOSPHATEMIA IN CHILDREN AND ADULTS CHALLENGES IN DIAGNOSIS

Diagnostic challenges

- Chronic hypophosphatemia can be difficult to diagnose¹:
 - Non-specific symptoms
 - Overlap with other metabolic disorders

Differential diagnosis is important²

• To ensure accurate identification of the primary aetiology and provide the best possible care for the patient

Presentation of two patient cases, including polling questions

1. Villa-Suárez JM, et al. Int J Mol Sci. 2021;22:4303; 2. Goyal R and Jialal I. Treasure Island (FL): StatPearls Publishing; 2024 Jan-. Available at https://www.ncbi.nlm.nih.gov/books/NBK551586/

7-year-old girl

SYMPTOMS

- Slow growth, otherwise healthy
- Limping and difficulty in running
- Several dental abscesses, 10 teeth extracted

LAB

 Basic laboratory work normal, including complete blood count and Ca, 25-OHD and PTH

Referred to diagnostic evaluation at 7 years

Ca, calcium; 25-OHD, 25-hydroxyvitamin D; PTH, parathyroid hormone Information courtesy of Prof. Mäkitie



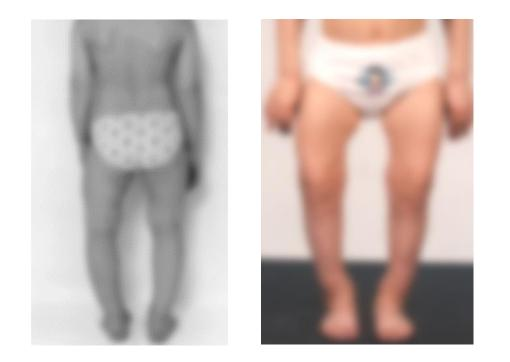

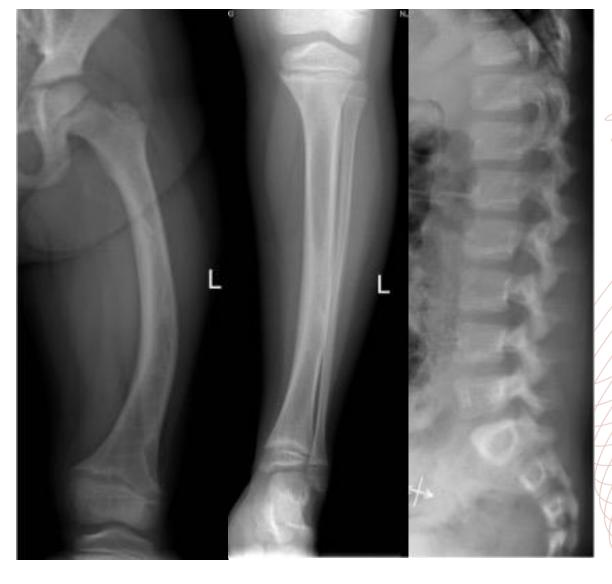

- Short stature (height 2.9 SDS)
- Lower limb deformities
- Wide wrists and ankles
- Rickets confirmed by radiography

SDS, standard deviation score Information courtesy of Prof. Mäkitie

LABORATORY WORK

Biochemistry

- Normal S-Ca, 25-OHD
- Low S-Pi, high U-Pi
- High ALP
- Normal PTH
- Normal 1,25(OH)₂D

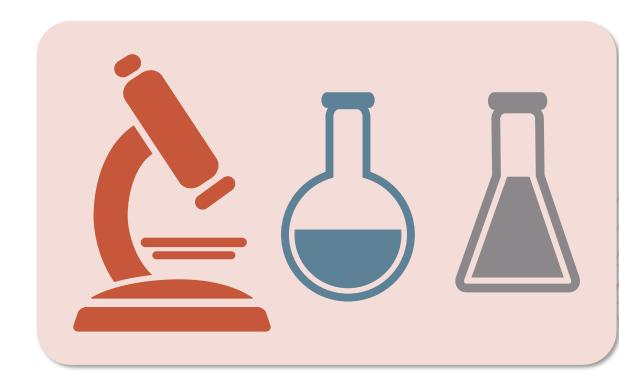

1,25(OH)₂D, 1,25-dihydroxyvitamin D; 25-OHD, 25-hydroxyvitamin D; ALP, alkaline phosphatase; PTH, parathyroid hormone; S-Ca, serum calcium; S-Pi, serum phosphate; U-Pi, urinary phosphate Information courtesy of Prof. Mäkitie

POLLING QUESTION 1

WHICH LABORATORY PARAMETER SUGGESTS THAT RICKETS IS NOT CAUSED BY CALCIUM OR VITAMIN D DEFICIENCY?

- A. Normal S-Ca
- B. High ALP
- C. Low S-Pi
- D. Normal PTH

PATIENT CASE 1 LABORATORY RESULTS

Biochemistry

- Normal S-Ca, 25-OHD
- Low S-Pi, high U-Pi
- High ALP
- Normal PTH
- Normal 1,25(OH)₂D
- Increased serum FGF23

Reducedtubularreabsorption



1,25(OH)2D, 1,25-dihydroxyvitamin D; 25-OHD, 25-hydroxyvitamin D; ALP, alkaline phosphatase; FGF23, fibroblast growth factor 23; PTH, parathyroid hormone; S-Ca, serum calcium; S-Pi, serum phosphate; U-Pi, urinary phosphate Information courtesy of Prof. Mäkitie

MAINTENANCE OF NORMAL PHOSPHATE BALANCE HIGH SERUM OR HIGH DIETARY PHOSPHATE

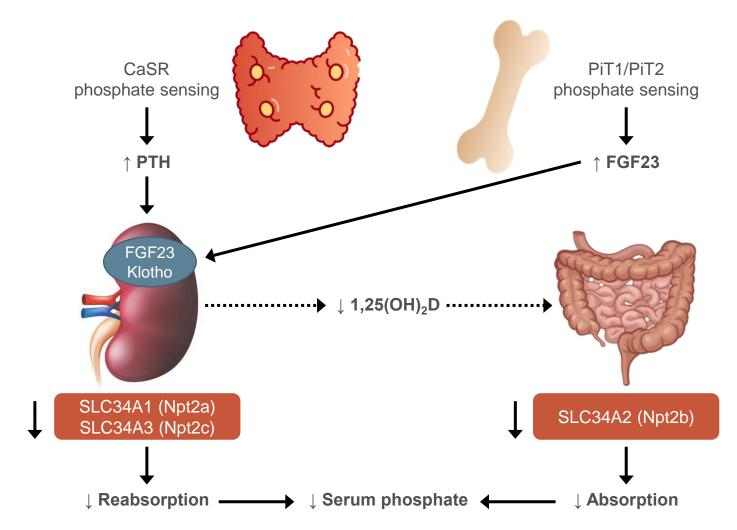

1,25(OH)₂D, 1,25-dihydroxyvitamin D; CaSR, calcium sensing receptor; FGF23, fibroblast growth factor 23; Npt2a/b/c, sodium-dependent phosphate transport protein 2a/b/c; PiT1/2, sodium-dependent phosphate transporter 1/2; PTH, parathyroid hormone Adapted from: Hernando N, et al. Physiol Rev. 2021;101:1-35

GENETIC DISORDERS LEADING TO HYPOPHOSPHATEMIA

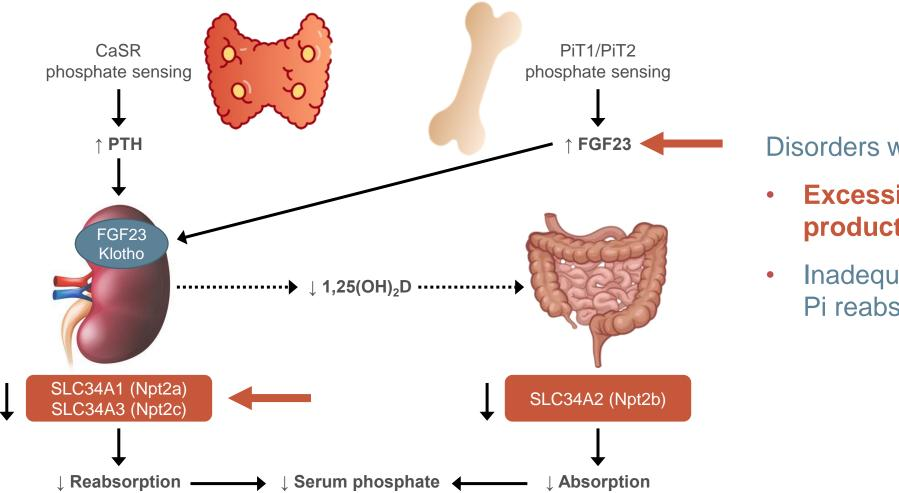

Disorders with:

- **Excessive FGF23** production
- Inadequate urinary Pi reabsorption

1,25(OH)2D, 1,25-dihydroxyvitamin D; CaSR, calcium sensing receptor; FGF23, fibroblast growth factor 23; Npt2a/b/c, sodium-dependent phosphate transport protein 2a/b/c; Pi, inorganic phosphate; PiT1/2, sodium-dependent phosphate transporter 1/2; PTH, parathyroid hormone Adapted from: Hernando N, et al. Physiol Rev. 2021;101:1-35

PATIENT CASE 1 PATIENT WAS DIAGNOSED WITH X-LINKED HYPOPHOSPHATEMIA (XLH)

	XLH	AD	AR
Prevalence	+++	+	+
Genes	PHEX	FGF23	DMP1, ENPP1, FAM20C
FGF23	ተተ	ተተ	ተተ

- A gene panel including these genes and several others confirmed a heterozygous PHEX mutation
- **No family history**, the parents were mutation negative

AD, autosomal dominant; AR, autosomal recessive; DMP1, dentin matrix acidic phosphoprotein 1; ENPP1, ectonucleotide pyrophosphatase/phosphodiesterase 1; FAM20C, family with sequence similarity 20, member C; FGF23, fibroblast growth factor 23; PHEX, phosphate-regulating gene with homologies to endopeptidases on the X chromosome;

X-LINKED HYPOPHOSPHATEMIA (XLH) SYMPTOMATOLOGY AND PATHOPHYSIOLOGY IN CHILDREN

OVERVIEW¹

PAEDIATRIC

Delayed and disproportionate growth

Craniosynostosis

Rickets

Delayed motor development and gait abnormalities Short stature Deformity of weightbearing limbs Tooth abscesses Excessive dental caries Osteomalacia Bone and joint pain Joint stiffness Muscle pain and weakness Chiari malformation Gait abnormalities Diminished quality of life including psychosocial impact

EXAMPLES²

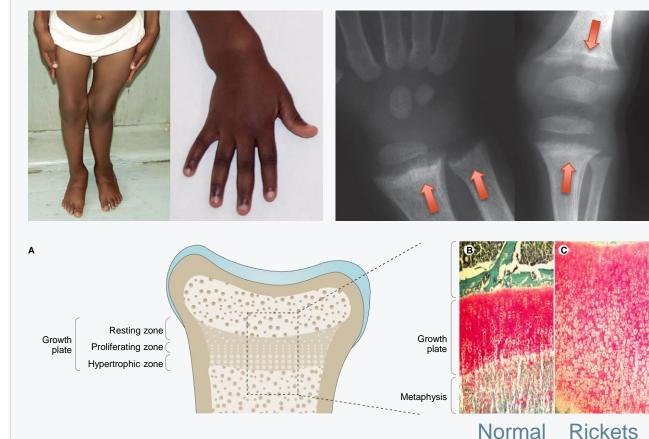

19

X-LINKED HYPOPHOSPHATEMIA (XLH) CONVENTIONAL TREATMENT: NORMALISE MINERALISATION

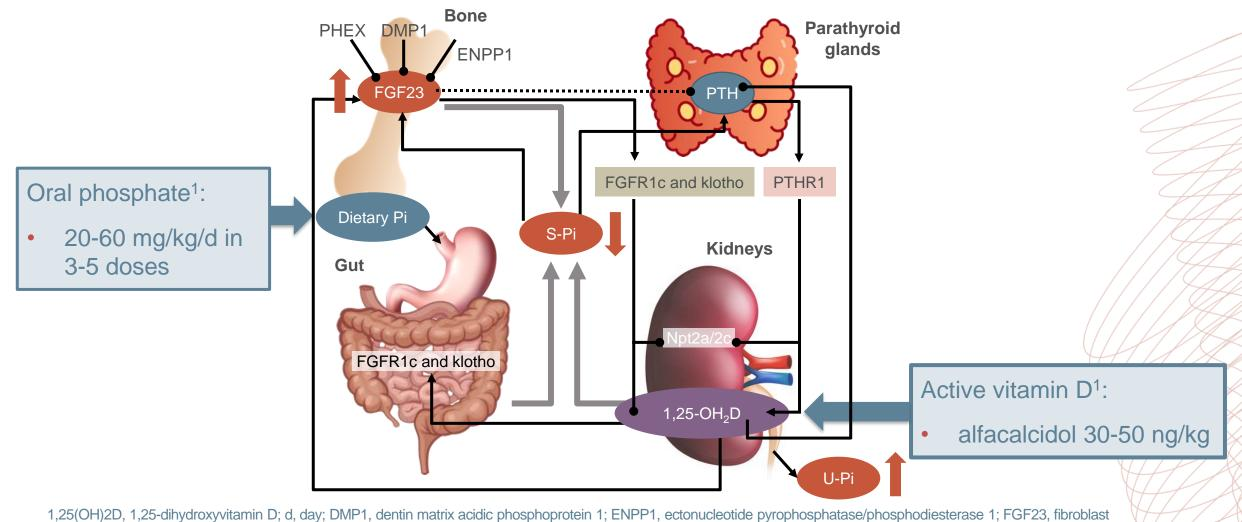

1,25(OH)2D, 1,25-dihydroxyvitamin D; d, day; DMP1, dentin matrix acidic phosphoprotein 1; ENPP1, ectonucleotide pyrophosphatase/phosphodiesterase 1; FGF23, fibroblast growth factor 23; FGFR1c, fibroblast growth factor receptor 1 isoform c; Npt2a/2c, sodium-dependent phosphate transport protein 2a/2c; PHEX, phosphate-regulating gene with homologies to endopeptidases on the X chromosome; Pi, inorganic phosphate; PTH, parathyroid hormone; PTHR1, PTH receptor 1; S-Pi, serum phosphate; U-Pi, urinary phosphate Figure adapted from Bergwitz C, et al. N Engl J Med. 2011;365:1625-35; 1. Haffner D, et al. Nat Rev Nephrol. 2019;15:435-455

20

POLLING QUESTION 2

WHAT IS THE MAIN BIOCHEMICAL TREATMENT GOAL WITH CONVENTIONAL TREATMENT OF XLH?

- A. Normalise U-Pi
- B. Normalise S-Pi
- C. Normalise ALP
 - D. Normalise PTH

X-LINKED HYPOPHOSPHATEMIA (XLH) CONVENTIONAL TREATMENT: NORMALISE MINERALISATION

Conventional treatment^{1,2}

- Oral phosphate: 20–60 mg/kg/d in 3–5 doses
- Active vitamin D: alfacalcidol 30– 50 ng/d
- Targets in biochemistry
- Normalise ALP
- Avoid:
 - Secondary hyperparathyroidism
 - Hypercalciuria
- Accept hypophosphatemia

Impact of treatment^{3,4,5}

- Conventional treatment is challenging
- Complications
 - Nephrocalcinosis
 - Secondary and tertiary hyperparathyroidism
- Incomplete treatment response
 - Partial healing of rickets
 - Often no catch-up growth
 - Residual deformities
 - Less frequent dental problems

ALP, alkaline phosphatase; d, day;

1. Bergwitz C, et al. N Engl J Med. 2011;365:1625-35; 2. Haffner D, et al. Nat Rev Nephrol. 2019;15:435-455; 3. Eddy MC, et al. Bone. 1997;21:515-20; 4. Park E and Kang HG. Clin Exp Pediatr. 2024;67:17-25; 5. Mao M, et al. J Clin Endocrinol Metab. 2020;105:3243-3249;

X-LINKED HYPOPHOSPHATEMIA (XLH) TREATMENT: NORMALISE MINERALISATION

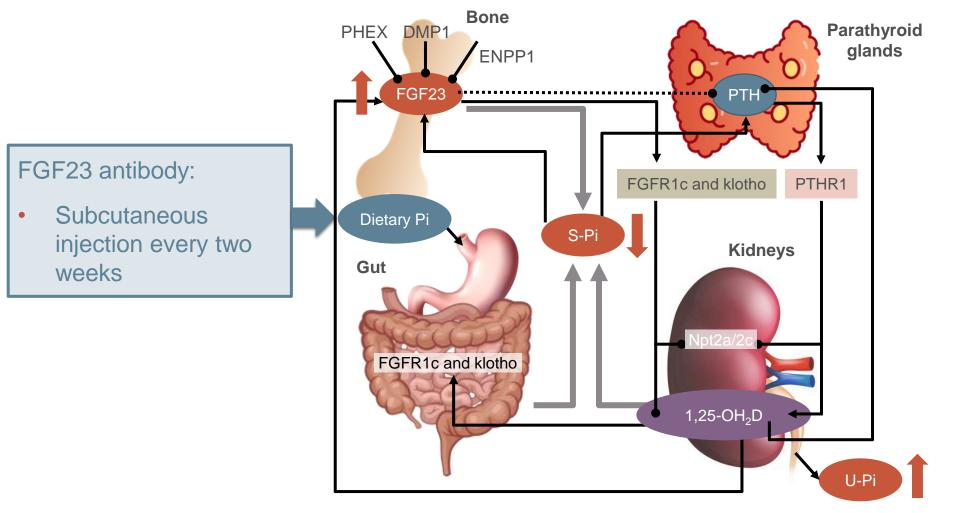

1,25(OH)2D, 1,25-dihydroxyvitamin D; DMP1, dentin matrix acidic phosphoprotein 1; ENPP1, ectonucleotide pyrophosphatase/phosphodiesterase 1; FGF23, fibroblast growth factor 23; FGFR1c, fibroblast growth factor receptor 1 isoform c; NaPi-IIa/c, sodium-phosphate cotransporter type IIa/c; PHEX, phosphate-regulating gene with homologies to endopeptidases on the X chromosome; Pi, inorganic phosphate; PTH, parathyroid hormone; PTHR1, PTH receptor 1; S-Pi, serum phosphate; U-Pi, urinary phosphate Figure adapted from Bergwitz C, et al. N Engl J Med. 2011;365:1625-35

23

X-LINKED HYPOPHOSPHATEMIA (XLH) A LIFE-LONG DISEASE

XLH **disease burden** progresses from childhood to adulthood¹

- The symptoms of XLH accumulate over time
- Adults transitioning from paediatric to adult health care are at risk of poor outcomes
 - A well-supported transition is needed

PAEDIATRIC

Delayed and disproportionate growth Craniosynostosis Rickets Delayed motor

development and gait abnormalities Short stature Deformity of weightbearing limbs Tooth abscesses Excessive dental caries Osteomalacia Bone and joint pain Joint stiffness Muscle pain and weakness Chiari malformation Gait abnormalities Diminished quality of life including psychosocial impact

ADULT

Fractures (including insufficiency fractures and looser zones) Osteoarthritis Extraosseous calcification including: • Enthesiophytes • Enthesopathy • Spinal stenosis Hearing loss Disability that

Disability that impacts ability to work

Figure adapted from Beck-Nielsen et al.²

PATIENT CASE 1 SUMMARY AND LEARNING POINTS

- Phosphate homeostasis is tightly regulated
- Genetic defects may lead to hypo- or hyperphosphatemia
 - The hormone FGF23 is the main player in pathogenesis
- XLH is the most common genetic form of hypophosphatemia
 - Conventional treatment
 - FGF23 antibody treatment
- XLH is a life-long disease

POLLING QUESTION 1

WHAT CLINICAL HISTORY FINDINGS SHOULD PROMPT URGENT REFERRAL TO A METABOLIC BONE SPECIALIST FOR FURTHER INVESTIGATION IN A PATIENT SUSPECTED OF HAVING TUMOUR-INDUCED OSTEOMALACIA (TIO)?

- A. History of recurrent infections
- B. Sudden onset of bone abnormalities and fractures without history of trauma in a previously healthy individual
 - C. History of chronic back pain with no improvement despite conservative treatment
 - D. History of travel to endemic areas for bone diseases

55-year-old male

• No family history of bone fragility

DISEASE PRESENTATION

- Multiple vertebral and axial fragility fractures over the last 4 years
- No apparent trauma

MEDICAL AND SOCIAL HISTORY

- Healthy and physically active as a young man
- No major clinical problems and surgeries prior to the last 4 years
- Lawyer and father of two healthy children

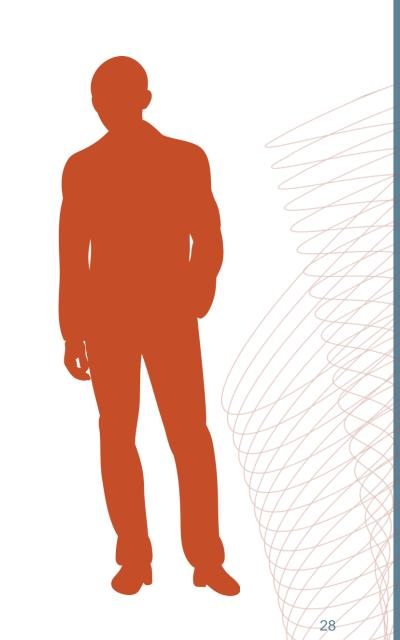

PATIENT CASE 2 HISTORY OF PRESENT ILLNESS

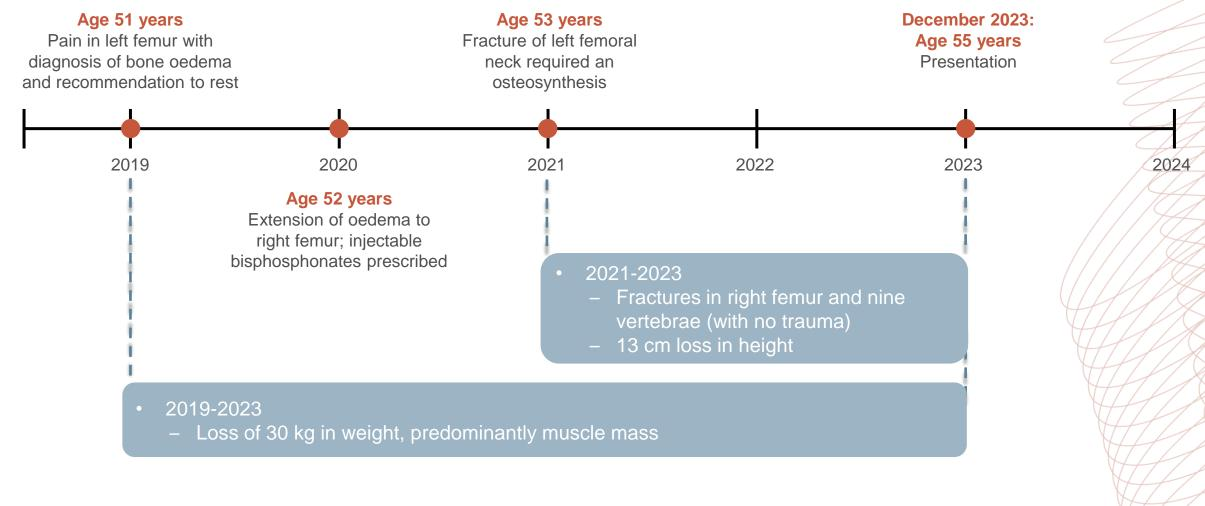

29

PATIENT CASE 2 BIOCHEMICAL AND BONE ASSESSMENTS

Biochemistry at first examination: Dec 2018

Test, unit	Reference range	Value
Serum Ca, mg/dL	8.2-10.6	9.7
24-hr urine Ca, mg/day	100-300	45
Serum Pi, mg/dL	2.5-4.5	1.69
24-hr urine Pi, mg/day	400-1,300	2,256
25(OH)D, ng/mL	30-100	42.5
PTH, pg/mL	11-67	86.8
Bone ALP, µg/mL	6-30	89
β-CTx, ng/mL	0.115-0.748	1.280

Additional biochemistry at follow-up due to abnormal serum and urine levels

Test, unit	Reference range	Value
1,25(OH) ₂ D, pg/mL	15.2-90.1	8.9
FGF23, pg/mL	23.2-95.4	312

Bone densitometry

DEXA: L1-L4 T-score = **-3.5**

Text in red indicates a value outside the reference range

1,25(OH)₂D, 1,25-dihydroxyvitamin D; 25(OH)D, 25-hydroxyvitamin D; β-CTx, carboxy-terminal cross-linked telopeptide of type I collagen ALP, alkaline phosphatase; Ca, calcium; DEXA, dual-energy X-ray absorptiometry; FGF23, fibroblast growth factor 23; hr, hour; L, lumbar; Pi, inorganic phosphate; PTH, parathyroid hormone

Information courtesy of Prof. Brandi

PATIENT CASE 2 INITIAL TREATMENT

Pharmacological therapy:

- Oral phosphate
- Calcitriol
- Aminobisphosphonates

Clear suspicion of tumour-induced osteomalacia (TIO):

- No family history of bone fragility
- Sudden onset of bone abnormalities and fractures without a history of trauma
- Hypophosphatemia and elevated serum FGF23

Modest improvement in pain and muscle symptoms

How to localise the tumour?

FGF23, fibroblast growth factor 23; TIO, tumour-induced osteomalacia Information courtesy of Prof. Brandi

TUMOUR-INDUCED OSTEOMALACIA (TIO) DIAGNOSTIC ALGORITHM

- Rare paraneoplastic syndrome
 - Overproduction of phosphaturic hormones, as FGF23, by tumours (associated with tumours that are mesenchymal in nature)¹
- Different than XLH, TIO is usually diagnosed in the adult patient²
- Algorithm for its management has been published

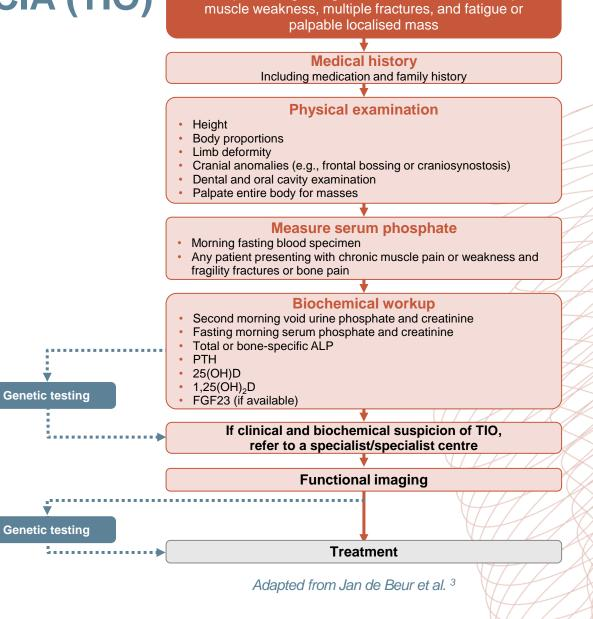

Patient presenting with generalised musculoskeletal pain,

1,25(OH)2D, 1,25-dihydroxyvitamin D (calcitriol); 25(OH)D, 25-hydroxyvitamin D; ALP, alkaline phosphatase; FGF23, fibroblast growth factor 23; XLH, X-linked hypophosphatemia

1. Alonso G and Varsavsky M. Endocrinología y Nutrición (English Edition). 2016;63:181-186; 2. Laurent MR, et al. GeneReviews® [Internet]. Adam MP, Feldman J, Mirzaa GM, et al., editors. Seattle (WA): University of Washington, Seattle; 1993-2024. Available at https://www.ncbi.nlm.nih.gov/books/NBK83985/; 3. Jan de Beur, SM, et al. J Intern Med. 2023;293:309-328

TUMOUR LOCALISATION PROCESS (3 MONTHS) ASSESSMENT RESULTS

Negative

- CT scan
- MRI scan
- FDG-PET/CT scan
- SPECT/CT (¹¹¹Indium-octreotde-scinti) scan

Positive

- PET/CT (⁶⁸Gallium-DOTANOC) scan (X-ray negative) at level of right femoral trochanter
- Selective venous catheterisation revealed higher FGF23 at the level of the right common femoral vein compared with the left common femoral vein (644.6 pg/mL and 325.6 pg/mL, respectively)

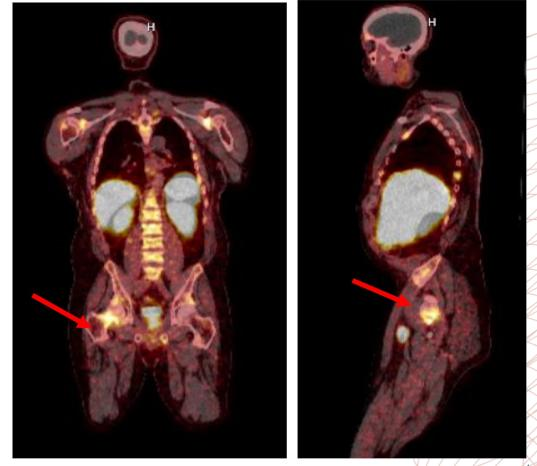

Example of a positive PET/CT scan demonstrating marked tracer uptake

CT, computed tomography; FDG-PET/CT, fluorodeoxyglucose positron emission tomography/CT; FGF23, fibroblast growth factor 23; MRI, magnetic resonance imaging; PET, positron emission tomography; SPECT, single photon emission computed tomography 1. Chen DW, et al. Clin Diabetes Endocrinol. 2020;6:12 Information courtesy of Prof. Brandi

POLLING QUESTION 2

WHAT IS THE SUGGESTED NEXT STEP AFTER LOCALISATION OF THE TUMOUR IN A PATIENT WITH TIO?

- A. Stop treatment with oral phosphate and calcitriol
- B. Perform a biopsy of the localised tumour for histological diagnosis
- C. Schedule the patient for surgical removal of the tumour
- D. Conduct a follow-up imaging study to monitor tumour growth

TUMOUR-INDUCED OSTEOMALACIA TREATMENT ALGORITHM

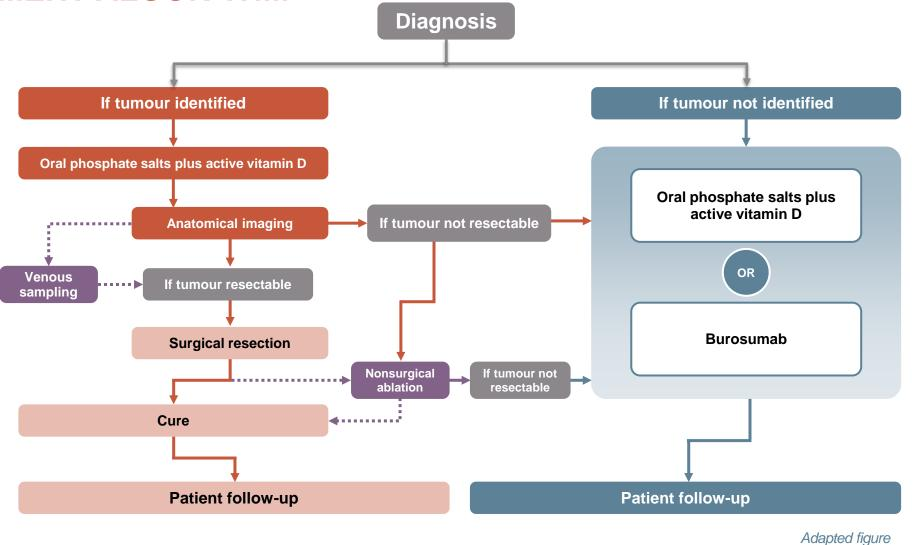



DEFINITIVE MANAGEMENT TUMOUR REMOVAL

The tumour was successfully removed from the right femoral trochanter:

- Histologically diagnosed as an osteoblastoma, positive for FGF23 peptide with staining
- 24 hours post-surgery, FGF23 values dropped to 16.4 pg/mL
- Shortly after surgery, the patient was able to walk without help and went back to skiing

Following surgery, the patient made good clinical recovery

PATIENT CASE 2 SUMMARY AND LEARNING POINTS

- This patient suffered multiple vertebral and axial fragility fractures without an apparent cause for 4 years before being diagnosed and undergoing successful surgical treatment
- A clinical history of **sudden onset of bone abnormalities and fractures** without history of trauma in a previously healthy individual should prompt **urgent referral** to a metabolic bone specialist for further investigation
- A full clinical examination, biochemical investigation and specialised imaging may be required to make a final diagnosis of TIO and to localise the tumour(s)
 - Many patients suffer for years because their tumour is not localised, is not amenable to surgery or is in an inaccessible location
- PET/CT (⁶⁸Gallium-DOTANOC) may reveal tumour(s) even if not detected by other imaging techniques

CT, computed tomography; PET, positron emission tomography; TIO, tumour-induced osteomalacia; XLH, X-linked hypophosphatemia Information courtesy of Prof. Brandi

KEY CLINICAL TAKEAWAYS

KEY CLINICAL TAKEAWAYS DIFFERENTIAL DIAGNOSIS OF CHRONIC HYPOPHOSPHATEMIA IN CHILDREN AND ADULTS

- Phosphate homeostasis is tightly regulated. FGF23 plays a key role in the mechanisms involved in disorders linked to phosphate wasting
- Hypophosphatemia can have genetic or physiological causes. Genetic causes continue throughout the life of the patient and transition of care from childhood to adulthood is crucial
- Skeletal deformities in childhood and sudden onset of bone abnormalities and fractures without a history of trauma in a previously healthy adult should prompt suspicion of rare bone disorders, such as XLH and TIO
- Several guidelines on the management of chronic hypophosphatemia exist (XLH and TIO). Updates are expected to be published soon



COR2ED Bodenackerstrasse 17 4103 Bottmingen SWITZERLAND

Dr. Froukje Sosef MD



+31 6 2324 3636

froukje.sosef@cor2ed.com

Dr. Antoine Lacombe Pharm D, MBA



+41 79 529 42 79



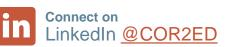



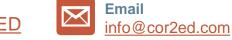



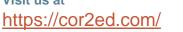



0

Heading to the heart of Independent Medical Education since 2012

COR2ED THE HEART OF MEDICAL EDUCATION